

Parkinson Disease and Parkinson-Plus Syndromes

Samuel Komoly MD PhD DSc

[http--neurology.pote.hu](http://neurology.pote.hu)

James Parkinson
„An Essay on the Shaking Palsy“
(1817)

- „ It is now recognized, that there are many causes of ‘shaking palsy’ or parkinsonism, with frequent clinical misclassification: even if strict clinical diagnostic criteria are used an accuracy of diagnosis of around 80% is to be expected“

Greenfield'Neuropathology, 7th Ed, 2002

Synucleinopathies

(alpha-synuclein)

- Parkinson Disease
- Inherited PD (PARK 1-4)
- Cortical Lewy body disease
- „incidental Lewy-body disease“
- Multiple system atrophy (Papp-Lantos inclusion)

(synuclein is a presynaptic protein, function unknown)

Taupathies

(abnormal phosphorylated tau protein)

- Progressive supranuclear palsy (Steele-Richardson_Olszewski sy.)
- Corticobasal degeneration
- **„variants of frontotemporal demencia parkinsonism linked to chromosome 17“** – tau gene)

(tau is microtubule-associated protein mapped to the long arm of chromosome 17)

Parkinson Disease pathology

- The major neuropathologic findings is a loss of pigmented dopaminergic neurons in the substantia nigra
- and the presence of **Lewy** bodies.



Parkinson Disease pathology

- The major neuropathologic findings is a loss of pigmented dopaminergic neurons in the substantia nigra



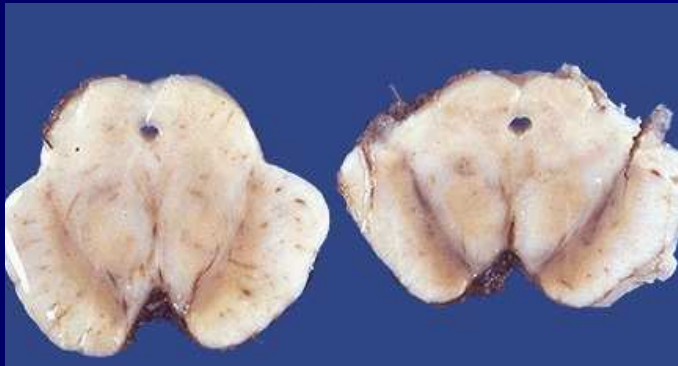

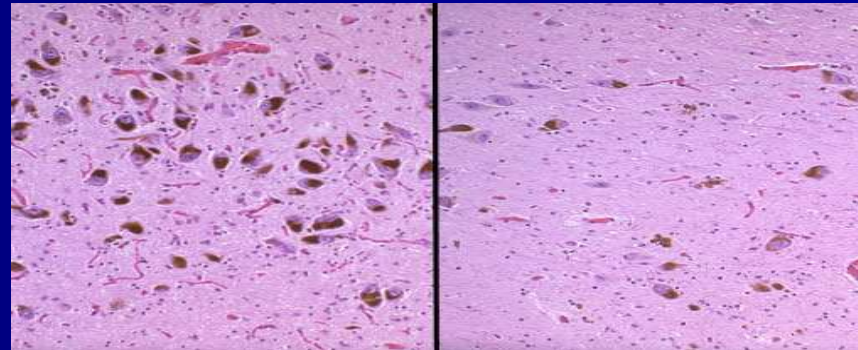

- The loss of dopaminergic neurons starts in the ventral lateral substantia nigra.
- Approximately 60-80% of dopaminergic neurons have already been lost before clinical symptoms appear

Lewy bodies

- Lewy bodies within pigmented neurons of the substantia nigra is characteristic for Parkinson Disease
- Lewy bodies also are found in the cortex (Lewy body dementia), nucleus basalis, locus ceruleus, intermediolateral column of the spinal cord, and other areas.
- Post mortem incidental Lewy bodies are found without clinical signs of parkinsonism.
- Incidental Lewy bodies have been hypothesized to represent the presymptomatic phase of PD.

Parkinson Disease pathology

1. The major neuropathologic findings is a loss of pigmented dopaminergic neurons in the (ventrolateral) substantia nigra
2. the presence of alpha-synuclein containing **Lewy** bodies in the pigmented neurons
3. **Globus pallidus, putamen, n. caudatus is unaffected**

Parkinson Disease clinical symptoms

- The incidence and prevalence of PD increase with age.
- The average age of onset is approximately 60 years.
- Onset in persons younger than 40 years is relatively uncommon.
- PD is about 1.5 times more common in men than in women.

Parkinson Disease

- PD is one of the most common neurological disorders
- affects approximately 1-2% of population older than 60 years.

Parkinson Disease epidemiology

- **prevalence**
100-200/100 000
- **incidence**
10-20/100 000
- **Sporadic (no increase of incidence among identical twins)**
environment? Pesticides?
- Very rare inherited familiar forms monogenic forms

The 3 cardinal signs of PD

- **resting tremor** (usual frequency is 3-5 Hz)
- **Rigidity** (increase in resistance to passive movement about a joint)
 - The resistance can be either smooth (lead pipe)
 - or cogwheeling.
 - Rigidity can be made more obvious with voluntary movement in the contra lateral limb
- **bradykinesia**
- ***2 of 3 are required to make the clinical diagnosis.***
- (Postural instability is the fourth cardinal sign, but it emerges late in the disease, usually after 8 years or more)

Parkinson Disease clinical symptoms

- most common initial symptom is resting tremor in an upper extremity.
- Onset of PD is *asymmetric*
- Over time: progressive bradykinesia, rigidity, and gait difficulty

Parkinson Disease clinical symptoms

- The resting tremor usually begins **in one upper** extremity and initially may be intermittent.
- During the course of illness the tremor may appear on the other side too, but **asymmetry** is still present
- the amplitude increases with stress and **decreases on innervation**, resolves during sleep.

Parkinson Disease clinical symptoms

- The initial symptoms of PD may be nonspecific and include fatigue and depression
- Some patients complain of aching or tightness in the shoulder region or calf
- The first affected arm may not swing fully when walking (synkinesis is decreased)
- Over time, axial posture becomes progressively flexed
- Decreased swallowing may lead to excess saliva and ultimately drool.
- Symptoms of autonomic dysfunction are common in the **later stage** of PD and include constipation, sweating abnormalities, sexual dysfunction, and seborrheic dermatitis.
- Sleep disturbances are common.

The best clinical predictors of PD

- **Asymmetry**
- Presence of resting tremor
- Good response to dopamine replacement therapy

Neuropathological entities with Parkinson symptoms

Synucleinopathies

(alpha-synuclein)

- Parkinson Disease
- Inherited PD (PARK 1-4)
- Cortical Lewy body disease
- „incidental Lewy-body disease”
- **Multiple system atrophy (Papp-Lantos disease)**

Taupathies

(abnormal phosphorylated tau protein)

- Progressive supranuclear palsy (Steele-Richardson-Olszewski sy.)
- Corticobasal degeneration
- **„variants of frontotemporal dementia parkinsonism linked to chromosome 17” – tau gene)**

Multiple system atrophy

- prevalence: 4.4/100 000 (UK)
- Duration of illness: 1-18 years
(average: 6.2 years)
- (PD prevalence: 100-200/100 000)

Multiple system atrophy

- Papp-Lantos inclusions in oligodendrocytes

- It has been
Discovered
in Budapest
by Gallyas silver
impregnation
(M. I. Papp, 1986)



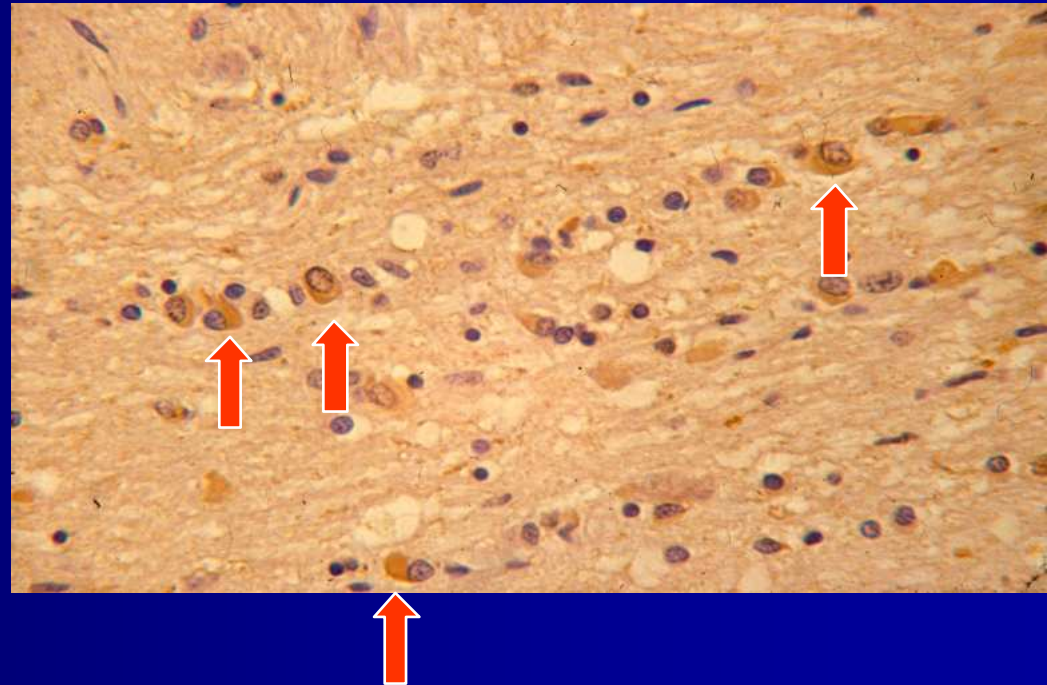

Multiple system atrophy: Papp-Lantos body (oligodendrocytes)

- **Papp M.I., Komoly S** (Clin Neuropath 1988, 7:195) „**Filamentous glial cytoplasmic inclusion in the CNS of *patients with various combinations of***
 - **striatonigral degeneration (snd)**
 - **olivopontocerebellar atrophy (opca),**
 - **and Shy-Drager syndrome (sds)**
„primer autonome failure“ severe orthostatic hypotension- „

Multiple system atrophy (MSA)

- **MSA-C:** oliva inferior olive, pontin nuclei, cerebellar hemisphere, vermi
- **MSA-P:** putamen, caudate nucleus, globus pallidus
- early-at beginning:
 - autonome symptoms,
 - postural instability

Multiple system atrophy: clinical symptoms

- 89% **parkinsonism** (akinetic-rigid symptoms, axial instability with frequent falls)
- Poor response to dopamine replacement therapy
- 78% **autonome dysfunctions**
orthostatic hypotension, incontinence, impotence
- 61% **pyramidal signs (Babinski)**
- 55% **cerebellar symptoms**
nystagmus, trunk-, limb-ataxia, intention-tremor, ataxic speech

Synucleinopathies

(alpha-synuclein)

- Parkinson Disease
- Inherited PD (PARK 1-4)
- Cortical Lewy body disease
- „incidental Lewy-body disease“
- Multiple system atrophy (Papp-Lantos disease)

Taupathies

(abnormal phosphorylated tau protein)

- Progressive supranuclear palsy (Steele-Richardson-Olszewski sy.)
- Corticobasal degeneration
- „variants of frontotemporal dementia parkinsonism linked to chromosome 17“ – tau gene)

Progressive supranuclear palsy (PSP) - taupathy

- Described by Steele, Richardson, Olszewski 1964
- prevalence: 1/100 000 (UK)
- male : female = 2:1
- Progressive course, average duration: : 5.3 years
- Onset: over 40 years, (typically in 6-7. decades)

Progressive supranuclear palsy (PSP) - major clinical symptoms

- **Postural instability, frequent falls** (early in course of illness) freezing, axial rigidity, bradykinesis
- **impaired vertical gaze** (downwards) (which can be overcome by vertical doll's-eyes maneuvers.)
- apraxia of eyelid opening or closure
- dysarthria, dysphagia
- Frontal lobe symptoms
 - echolalia, palilalia, perseveration, apathy, dementia

Synucleinopathies

(alpha-synuclein)

- Parkinson Disease
- Inherited PD (PARK 1-4)
- Cortical Lewy body disease
- „incidental Lewy-body disease“
- Multiple system atrophy (Papp-Lantos inclusion)

Taupathies

(abnormal phosphorylated tau protein)

- Progressive supranuclear palsy (Steele-Richardson-Olszewski sy.)
- **Corticobasal degeneration**
- **„variants of frontotemporal dementia parkinsonism linked to chromosome 17“ – tau gene)**

Corticobasal degeneration (taupathy)

- Asymmetric
frontal,
parietal
premotor
cortex
atrophy

tau positive astrocyte plaques

Corticobasal degeneration: clinical symptoms

- Rare disorder, onset in 6-7. decade, survival: 5-10 years **progressive course**

Cortical (parietal):- apraxia,

- cortical sensory loss
- „alien hand“

Motor signs: - akinetic-rigid sy, no response to L-DOPA

- dystonia
- myoclonus
- chorea
- postural/kinetic tremor

Synucleinopathies

(alpha-synuclein)

- Parkinson Disease
- Inherited PD (PARK 1-4)
- Cortical Lewy body disease (dementia, hallucinations)
- „incidental Lewy-body disease“
- Multiple system atrophy (Papp-Lantos inclusion)

Taupathies

(abnormal phosphorylated tau protein)

- Progressive supranuclear palsy (Steele-Richardson-Olszewski sy.)
- Corticobasal degeneration
- (Parkinsonism) dementia-amyotrophic lateral sclerosis complex
- **„variants of frontotemporal dementia parkinsonism linked to chromosome 17“ – tau gene)**

Clinical clues suggestive of Parkinson-plus syndromes

- **Lack of response to levodopa/carbidopa or dopamine agonists** in the early stages of the disease
- Early onset of dementia
- **Early onset of postural instability**
- **Early onset of hallucinations or psychosis** with low doses of levodopa/carbidopa or dopamine agonists
- Ocular signs, such as **impaired vertical gaze**, blinking on saccade, square-wave jerks, nystagmus, blepharospasm, and apraxia of eyelid opening or closure
- **Pyramidal tract signs** not explained by other cause (such stroke, MS etc)
- **Autonomic symptoms** (postural hypotension and incontinence **early** in the course of the disease)
- Prominent motor apraxia, alien-limb phenomenon
- **Marked symmetry of signs in early stages of the disease**
- Axial symptoms more prominent than affection of extremities

Synucleinopathies

(alpha-synuclein)

- Parkinson Disease
- Inherited PD (PARK 1-4)
- Cortical Lewy body disease
- „incidental Lewy-body disease“
- Multiple system atrophy (Papp-Lantos inclusion)

Taupathies

(abnormal phosphorylated tau protein)

- Progressive supranuclear palsy (Steele-Richardson-Olszewski sy.)
- Corticobasal degeneration
- **„variants of frontotemporal dementia parkinsonism linked to chromosome 17“** – tau gene)